

# IJB M

---

*International Journal of*  
**BIOMEDICINE**



ISSN 2158-0510

Available online at  
[www.ijbm.org](http://www.ijbm.org)

## COVID-19

- Oxidative Stress Intensity in Children and Adolescents with a New Coronavirus Infection**  
L. Rychkova, M. Darenskaya, N. Semenova, et al. .... 242

## Reproductive Health

- Reproductive Attitudes and Sexual Behavior of Women and Men Living with HIV**  
O. Leshchenko, M. Bazyayeva, A. Labygina ..... 247

## Occupational Health

- The Influence of Sustained Mercury Exposure on Prothrombin Time and Partial Thromboplastin Time among Sudanese Gold Mining Workers**  
R. E. Tadros, E. I. Abdallah, A. E. Omer, et al. .... 251

## Burnout and Stress among Healthcare Workers at Primary Healthcare Centers:

- The Role of COVID-19 Pandemic**  
M. El-Ghareap Hassan, M. G. Elsehrawy, M. M. Eltayeb, et al. .... 256

## Sports Medicine

- Saliva Crystallization Features in Young People with Different Levels of Physical Activity**  
A. Martusevich, T. Sinitsyna, A. Surovegina, et al. .... 265

## Dermatology

- Erbium YAG Laser in the Treatment of Androgenetic Alopecia**  
F. Azimova, R. Zakirov, I. Nurmatova ..... 269

## Dentistry

- Association between Hypodontia of the Permanent Lateral Incisors and other Dental Anomalies in School Children Aged 12-16 Years in Kosovo**  
A. Reshitaj, K. Reshitaj, E. Musliu, K. Hoxha ..... 273

## Correction of the State of Enamel Mineral Metabolism in Persons with Decompensated Caries at Various Times after Oral Cavity Sanitation

- B. Shumilovich, A. Sushchenko, A. Podoprigora, D. Shishkin, et al. .... 279

## Prevalence and Characteristics of Impacted Third Molars in a Kosovar Population:

- A Cross-Sectional Study**  
Z. S. Dalipi, F. K. Koçani, Z. O. Sejfiija ..... 284

## Experimental Medicine

- Experimental Evaluation of Hemostatic Agents and Powdered Sorbent Effectiveness on the Dynamics of Blood Aggregate State Regulation using the Method of Thromboelastography**  
A. Vorontsov, Yu. Parkhisenko, E. Cherednikov, et al. .... 289

## Experimental Biology

- Antibacterial Control of an Extremely Low Frequency Electric Field on *Escherichia coli***  
A. A. Abd-Elghany, E. A. Mohamad, F. M. Ali, et al. .... 293

## Medicinal Plants

- Potential Anticoagulant Activity of *Thymus atlanticus* Leaves Part in vitro on Normal Plasma Samples**  
M. A. Elhussein, A. Ahmad, Y. M. Elmosaad, H. Ali Waggiallah ..... 299

## Novel Technology and Devices

- Program Development for Choosing a Surgical Treatment Option and Mathematical Prediction of Findings in Patients with Postoperative Median Abdominal Hernias**  
D. Arapov, E. Cherednikov, S. Skorobogatov, et al. .... 303

## Results of Evaluation of the Physical and Mechanical Properties of a New Suture Material with Miramistin Coating

- A. Mosolova, B. Sukovatykh, M. Zatolokina, et al. .... 308

## CASE REPORT

- Effective Management of Non-Surgical Periodontal Treatment in a Patient with Severe Gingival Enlargement and Periodontal Bone Loss: A Case Report**  
Z. S. Dalipi, F. Dragidella, D. K. Dragidella ..... 311

## READER SERVICES

- Instructions for Authors** ..... 316

## Erbium YAG Laser in the Treatment of Androgenetic Alopecia

Fatima V. Azimova<sup>1</sup>, PhD, ScD; Rustam R. Zakirov<sup>1\*</sup>; Iroda B. Nurmatova<sup>2</sup>, PhD

<sup>1</sup>Center for the Development of Professional Qualification of Medical Workers

<sup>2</sup>Tashkent Medical Academy, Tashkent, Uzbekistan

### Abstract

The article presents data on the effectiveness of the 2940 nm wavelength erbium-doped yttrium aluminum garnet laser (Er:YAG) in the treatment of androgenetic alopecia (AA) in 85 men. All AA patients underwent a video trichodermoscopy examination of the scalp using an Aramo-SG video camera (Korea) with  $\times 60$  and  $\times 200$  lenses, and the Trichoscience diagnostic program. The results of the study were evaluated by videotrichodermoscopy by the presence of atrophied HF before and after 3 months of laser therapy. A 3-month erbium laser treatment using a 2940-nm Er:YAG laser along with the conventional therapy showed a high efficiency, which was expressed in a decrease in microfibrosis around the hair follicles and an increase in hair growth in the anagen stage. (*International Journal of Biomedicine*. 2022;12(2):269-272.)

**Key Words:** androgenetic alopecia • erbium laser • microfibrosis • trichoscopy

**For citation:** Azimova FV, Zakirov RR, Nurmatova IB. Erbium YAG Laser in the Treatment of Androgenetic Alopecia. *International Journal of Biomedicine*. 2022;12(2):269-272. doi:10.21103/Article12(2)\_OA12

### Abbreviations

AA, androgenetic alopecia; EL, erbium laser; HF, hair follicles.

### Introduction

One of the most common causes of hair loss is androgenetic alopecia (AA), which dramatically reduces the quality of life, since the awkward appearance can lead to psychological maladaptation. According to some authors, up to 70% of men and 40% of women experience AA. AA is a progressive baldness caused by the action of androgens on the hair follicles.<sup>(1,2)</sup> The main reason for the development of AA is the activation of the androgen receptor, resulting in a shortening of the anagen, or growth phase, in the normal hair-growth cycle. Circulating free testosterone either binds to intracellular androgen receptors in the hair bulb and dermal papilla<sup>(3-5)</sup> or is metabolized to dihydrotestosterone by the enzyme 5- $\alpha$ -reductase.<sup>(6)</sup>

In recent years, lasers and various light sources have been widely used in medicine, in particular in dermatocosmetology.

It is well known that Low Level Laser Therapy and the 1550 nm Erbium Glass Fractional Laser are highly effective in treating all forms of hair loss by stimulating hair follicles. But today, we also have the 2940 nm wavelength erbium-doped yttrium aluminum garnet (Er:YAG) laser, which is able to penetrate into the dermis to a depth of 3-4 mm, and energy absorption occurs in the area of the dermal papilla, resulting in an increase in blood circulation of the papilla and activation of metabolism in the hair follicle.<sup>(7-9)</sup>

Effects of using the 2940 nm wavelength Er:YAG in AA:<sup>(10-12)</sup>

- ✓ Activation of mitosis, proliferation in the cells of the hair follicles, which leads to a lengthening of the anagen phase and the growth of new hair.
- ✓ Resorption of microfibrosis of hair follicles (HF) because EL generates radiation in the form of microfractional “columns” that penetrate the dermis and cause tissue heating, which leads to a powerful anti-inflammatory effect and a decrease in fibrosis of the scalp skin. The epidermis receives minimal damage, which disappears after a few days and which is one of the indisputable

\*Corresponding author: Rustam R. Zakirov. Center for the Development of Professional Qualification of Medical Workers, Tashkent, Uzbekistan. E-mail: [dr.tourist@mail.ru](mailto:dr.tourist@mail.ru)

advantages of this method in the treatment of AA.

- ✓ Anti-inflammatory effect (reducing the infiltration of HF by lymphocytes). Also, one of the likely mechanisms of action of erbium laser (EL) is the stimulation of apoptosis of T-lymphocytes.
- ✓ Activation of signaling pathways (Wnt, BMP, Shh, and FGF).  $\beta$ -catenin can induce the transition of the hair-growth cycle from the telogen phase to the anagen phase. It has also been reported that Wnt 10b can induce a telogen-to-anagen transition via canonical Wnt signaling pathways to promote hair follicle growth<sup>(13-17)</sup>

The purpose of this study was to evaluate the effectiveness of the 2940 nm wavelength Er:YAG laser in the treatment of male AA.

## Materials and Methods

We examined 105 men with AA aged 18 to 41 years. The main group consisted of 85 AA patients who received external laser therapy along with traditional therapy, including vitamin therapy, microelements, angioprotectors and specific blockers of hair follicles. The main group patients underwent laser therapy using the 2940-nm Fractional Er:YAG (Alma Harmony XL), handpieces 7×7mm, pulse energy 800-1200 mJ/cm<sup>2</sup>, pulse mode - Long, 1-2 passes along the partings of the scalp with an interval of 3 weeks for 3 months. The comparison group consisted of 20 AA patients who received only traditional therapy. The control group consisted of 35 healthy individuals.

The distribution of patients with AA according to the duration of the pathological process was as follows: disease duration of 1 to 5 years - 51.6%, up to 1 year - 24.8%, and from 5 up to 10 years - 23.6%. The results of a hormonal test for testosterone showed an increase in its concentration in the blood in only 4% of AA patients. Provoking factors for hair loss were stressful situations (62%), chronic diseases of the nose and throat (43%), and the use of hormonal drugs (28%).

All AA patients underwent a video trichodermatology examination of the scalp using an Aramo-SG video camera (Korea) with ×60 and ×200 lenses, and the Trichoscience diagnostic program. The main detail of the study was a phototrichogram, which allows one to differentiate AA from other forms of alopecia. For this study, an area of pronounced hair thinning was determined, usually in the parietal region of the scalp, and the hair was shaved with a trimmer in an area of 8×8mm. After 2 days, when among the shaved hair it was possible to detect hair that had grown by 1 mm (anagen) and the remaining hair of the same size (telogen), the areas were tinted with an ammonia-free hair dye and entered into a computer program (Trichoscience) using an ×60 lens.

The results of the study were evaluated by videotrichodermatology by the presence of atrophied HF before and after 3 months of laser therapy.

Statistical analysis was performed using the Statistica 10.0 software package (Stat-Soft Inc., USA). The mean (M) and standard error of the mean (SEM) were calculated. For data with normal distribution, inter-group comparisons were performed using Student's t-test. Differences of continuous variables

departing from the normal distribution, even after transformation, were tested by the Mann-Whitney U-test. A probability value of  $P < 0.05$  was considered statistically significant.

The study protocol was approved by the Ethics Committees of the Center for the Development of Professional Qualification of Medical Workers.

## Results and Discussion

According to the BASic and SPECific (BASP) classification of alopecia, in the main group, 36(42.3%) patients had type C2-C3, in which there was hair loss in the frontal and temporal areas of the scalp; 26(30.5%) patients had type M3, in which there were pronounced bald patches in the fronto-parietal region; and 23(27.2%) patients had U1, in which the bald patches of the frontal and parietal regions merged and only the hair of the occipital region of the scalp remained intact. A characteristic feature of the phototrichogram, carried out in the parietal zone, was an increased amount of velus hair and thinning hair (more than 45%) (Fig.1).

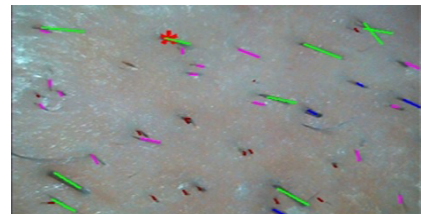

Fig. 1. Phototrichogram: AA type C2-C3.



Fig. 2. Dermoscopy: oily seborrhea

Fig. 3. HF in the telogen stage.

When examining the scalp under the ×200 lens, oily, sometimes dry seborrhea was more often noted; HF of the examined hair were mostly in the telogen stage (Fig. 2 and Fig. 3).

A study of the anagen and telogen phases in the main group patients showed a highly significant decrease in the number of hairs in the anagen phase and an increase in the number of hairs in the telogen stage in the parietal region, while the ratio of growth and resting phases in the occipital regions was not significant in type C2-C3 and significantly decreased in types M3 and U1. So, in AA patients with types C2-C3, M3 and U1 (Table 1), the number of hairs in the growth stage in the parietal region was  $58.4 \pm 3.1\%$ ,  $41.7 \pm 1.1\%$ , and  $32.1 \pm 0.8\%$ ,

respectively, while in the control group it was 87.1±4.3%. At the same time, the number of hairs in the resting stage was 41.6±1.8%, 58.3±2.4%, and 67.9±2.0% in C2-C3, M3, and U1 types, respectively.

**Table 1.**

**The number of hair (%) in the growth and resting stages in the control group and main group**

Scalp region/ hair growth cycle		Control group (n=35)	Main group: AA type		
			C2-C3 (n=36)	M3 (n=26)	U1 (n=23)
Parietal region	Anagen	87.1±4.3	58.4±3.1**	41.7±1.1**	32.1±0.8**
	Telogen	12.9±1.9	41.6±1.8**	58.3±2.4**	67.9±2.0**
Occipital region	Anagen	85.4±3.9	81.7±1.1	79.2±3.2	72.1±1.8**
	Telogen	14.6±2.3	18.3±2.4	20.8±1.4*	27.9±2.5**

\* -  $P < 0.05$ , \*\* -  $P < 0.01$  - relative to the control group

Trichoscopic criteria for atrophied HF in the form of “white” dots after EL therapy are shown in Table 2. Thus, in type C2-C3, the number of atrophied HF significantly decreased, compared to the initial level, and amounted to 11.4±2.17% versus 45.2±3.58%, with M3 type – 28.3±3.46% and 71.7±6.2%, respectively, and with U1 type – 54.8±7.11% and 88.6±5.91%, respectively.

**Table 2.**

**Atrophied HF (%) in the form of «white» dots after EL therapy**

AA type	Before treatment	P-value	After treatment
C2-C3 (n=36)	45.2±3.58	<0.001	11.4±2.17
M3 (n=26)	71.7±6.2	<0.001	28.3±3.46
U1 (n=23)	88.6±5.91	<0.001	54.8±7.11

**Table 3.**

**The effectiveness of the therapy in the study groups with AA**

Effectiveness of the therapy	Comparison group (n=20)		Main group (n=85)	
	n	%	n	%
Clinical recovery	-	-	-	-
Significant improvement	-	-	41	48.2
Improvement	7	35	27	31.8
No changes	11	55	16	18.8
Worsening	2	10	1	1.2

The effectiveness of the therapy in the study groups was evaluated on the basis of the following criteria (Table 3):

- ✓ Clinical recovery: full hair growth in the foci of hair loss
- ✓ Significant improvement: a growth of a large amount of hair (50%-70%) in the foci of hair loss
- ✓ Improvement: moderate hair growth in the foci of hair loss (25%-50%)
- ✓ No changes: lack of hair-growth dynamics
- ✓ Worsening: the appearance of new foci of hair loss and the absence of hair growth in old foci.

“Significant improvement,” “Improvement,” and “No changes” were found in 48%, 32%, and 19% of patients, respectively, against the background of EL therapy, and 0%, 35%, and 55%, respectively, in the control group.

## Conclusion

A 3-month erbium laser treatment using a 2940-nm Er:YAG laser along with the conventional therapy showed a high efficiency, which was expressed in a decrease in microfibrosis around the hair follicles and an increase in hair growth in the anagen stage.

## Competing Interests

The authors declare that they have no competing interests.

## References

1. Kelly Y, Blanco A, Tosti A. Androgenetic Alopecia: An Update of Treatment Options. *Drugs*. 2016 Sep;76(14):1349-64. doi: 10.1007/s40265-016-0629-5.
2. Lolli F, Pallotti F, Rossi A, Fortuna MC, Caro G, Lenzi A, Sansone A, Lombardo F. Androgenetic alopecia: a review. *Endocrine*. 2017 Jul;57(1):9-17. doi: 10.1007/s12020-017-1280-y.
3. Araviyskaya ER, Mikheev GN, Moshkalova IA, Sokolovsky EV. Alopecia. differential diagnosis. *Methods of therapy*. St. Petersburg: SOTIS; 2003. [in Russian].
4. Urysyak-Chubatka I, Kmets M, Bronyarchyk-Dyta G. [Evaluation of the diagnostic significance of dihydrotestosterone in patients with androgenetic alopecia]. *Trichology*. 2016;(4):32-45. [Article in Russian].
5. Adil A, Godwin M. The effectiveness of treatments for androgenetic alopecia: A systematic review and meta-analysis. *J Am Acad Dermatol*. 2017 Jul;77(1):136-141.e5. doi: 10.1016/j.jaad.2017.02.054.
6. Ovcharenko YuS. [Androgenetic alopecia. Update]. *Bulletin of Trichology. Internet Journal of the Union of Trichologists*. 2019. Available from: <http://www.trichology.pro/blogs/ovcharenko-yuliya/aga-update.html>. [Article in Russian].
7. Gundogan C, Greve B, Raulin C. Treatment of alopecia areata with the 308-nm xenon chloride excimer laser: case report of two successful treatments with the excimer laser. *Lasers Surg Med*. 2004;34(2):86-90. doi: 10.1002/lsm.20002.
8. Shukla S, Sahu K, Verma Y, Rao KD, Dube A, Gupta PK. Effect of helium-neon laser irradiation on hair follicle

- growth cycle of Swiss albino mice. *Skin Pharmacol Physiol*. 2010;23(2):79-85. doi: 10.1159/000265678.
9. Avram MR, Rogers NE. The use of low-level light for hair growth: part I. *J Cosmet Laser Ther*. 2009 Jun;11(2):110-7. doi: 10.1080/14764170902842531.
10. Kim SG, Kim EY, Kim YJ, Lee SI. The Efficacy and Safety of Ablative Fractional Resurfacing Using a 2,940-Nm Er:YAG Laser for Traumatic Scars in the Early Posttraumatic Period. *Arch Plast Surg*. 2012 May;39(3):232-7. doi: 10.5999/aps.2012.39.3.232.
11. Lapidoth M, Yagima Odo ME, Odo LM. Novel use of erbium:YAG (2,940-nm) laser for fractional ablative photothermolysis in the treatment of photodamaged facial skin: a pilot study. *Dermatol Surg*. 2008 Aug;34(8):1048-53. doi: 10.1111/j.1524-4725.2008.34204.x.
12. Lee WR, Pan TL, Wang PW, Zhuo RZ, Huang CM, Fang JY. Erbium:YAG laser enhances transdermal peptide delivery and skin vaccination. *J Control Release*. 2008 Jun 24;128(3):200-8. doi: 10.1016/j.jconrel.2008.03.003.
13. Rendl M, Polak L, Fuchs E. BMP signaling in dermal papilla cells is required for their hair follicle-inductive properties. *Genes Dev*. 2008 Feb 15;22(4):543-57. doi: 10.1101/gad.1614408.
14. Suda T, Arai F. Wnt signaling in the niche. *Cell*. 2008 Mar 7;132(5):729-30. doi: 10.1016/j.cell.2008.02.017.
15. Bierie B, Nozawa M, Renou JP, Shillingford JM, Morgan F, Oka T, Taketo MM, Cardiff RD, Miyoshi K, Wagner KU, Robinson GW, Hennighausen L. Activation of beta-catenin in prostate epithelium induces hyperplasias and squamous transdifferentiation. *Oncogene*. 2003 Jun 19;22(25):3875-87. doi: 10.1038/sj.onc.1206426.
16. Van Mater D, Kolligs FT, Dlugosz AA, Fearon ER. Transient activation of beta -catenin signaling in cutaneous keratinocytes is sufficient to trigger the active growth phase of the hair cycle in mice. *Genes Dev*. 2003 May 15;17(10):1219-24. doi: 10.1101/gad.1076103.
17. Lin WH, Xiang LJ, Shi HX, Zhang J, Jiang LP, Cai PT, et al. Lin ZL, Lin BB, Huang Y, Zhang HL, Fu XB, Guo DJ, Li XK, Wang XJ, Xiao J. Fibroblast growth factors stimulate hair growth through  $\beta$ -catenin and Shh expression in C57BL/6 mice. *Biomed Res Int*. 2015;2015:730139. doi: 10.1155/2015/730139.
-