



New Day in Medicine
Новый День в Медицине

NDM



TIBBIYOTDA YANGI KUN

Ilmiy referativ, marifiy-ma'naviy jurnal



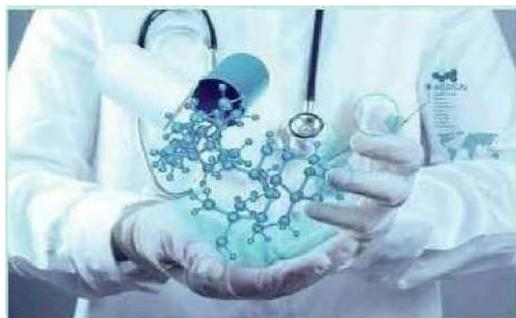

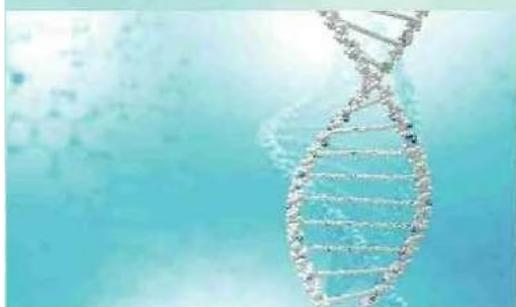

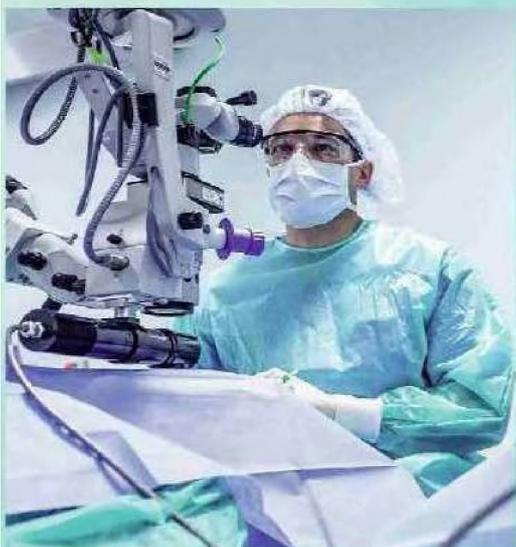

AVICENNA-MED.UZ



ISSN 2181-712X.
EiSSN 2181-2187

7(45)2022



Z

Z

AN UNUSUAL CASE OF BRONCHIAL OBSTRUCTION BY A FOREIGN BODY
(A case from practice)

Choriev B.A.² Tursunov H.Z.¹ Bakhirev I.I.¹ Ruziev Sh.I.³ Primov . .²

¹ Tashkent Medical Academy,

² Central Forensic Medical Examination of the Armed Forces of the Republic of Uzbekistan,

³Tashkent pediatric Medical Institute

Z Resume

Aspiration of foreign bodies is a common cause of airway obstruction. The article presents information about the features of unique clinical and morphological changes in the lungs as a result of a long stay of a foreign body in the bronchial tree. The difficulties of diagnosis in similar cases, the choice of treatment tactics, as well as the results of histological examination of lung tissue are reflected.

Key words: foreign body, bronchoscopy, pneumonia, alveolus, macrophage.

IV-V

15

200/2022).

IV-V

12,0 5,0 3,0
(197-



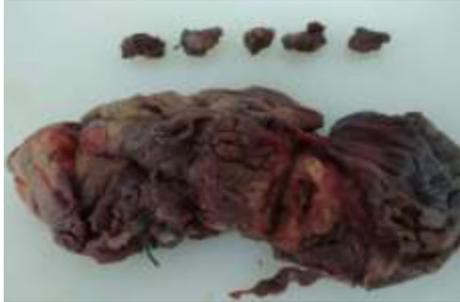

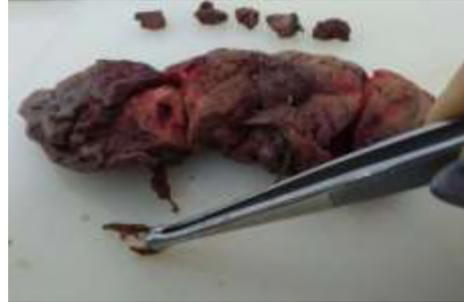

1- . 4-5

2- . IV-V



3- . ()

4- .

IV- (3,0 2,0 1,5) , - , -
 - , 1,6 . “ ”
 , 1,5 , - , -
 , - , -
 , - , -
 : -
 , (6-).
 () , -

()
(5-).

(3-5)

(
(buds),

(8-).

(7-).



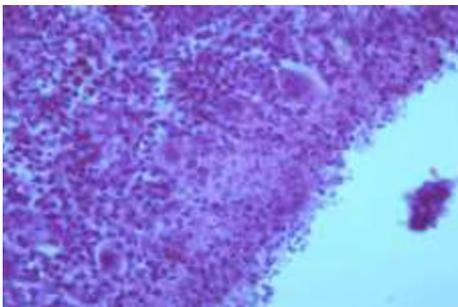

5-
()



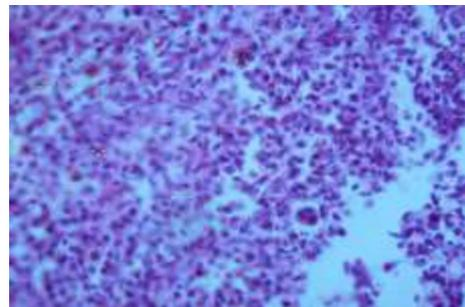

6- ()



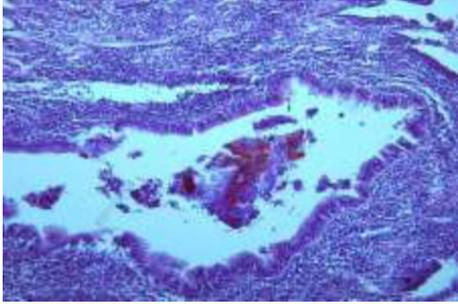

7- . ()



8- . ()

: () () ,

1. ^ // - 2015. . 174. - 5. - . 82-85.
2. // - 1997. - 3. - . 107-108.
3. , , 1956. 211 .
4. // - 2009. - 12. - . 51-52.
5. // 2013. - 5. - . 159-161.
6. Fener H., Schawohl P. Die nicht erkrankten chronischen bronchialen fiedkorner und ihre komplikationen //Z. Erkr. Atm. 1974. Bd. 140. S. 119-125.
7. Swanson K.L., Prakash U.B., Midthum D.E. Flexible bronchoscopic management of airway foreign bodies in children //Chest. - 2002. Vol. 121. - P. 1695-1700.

^ 09.06.2022